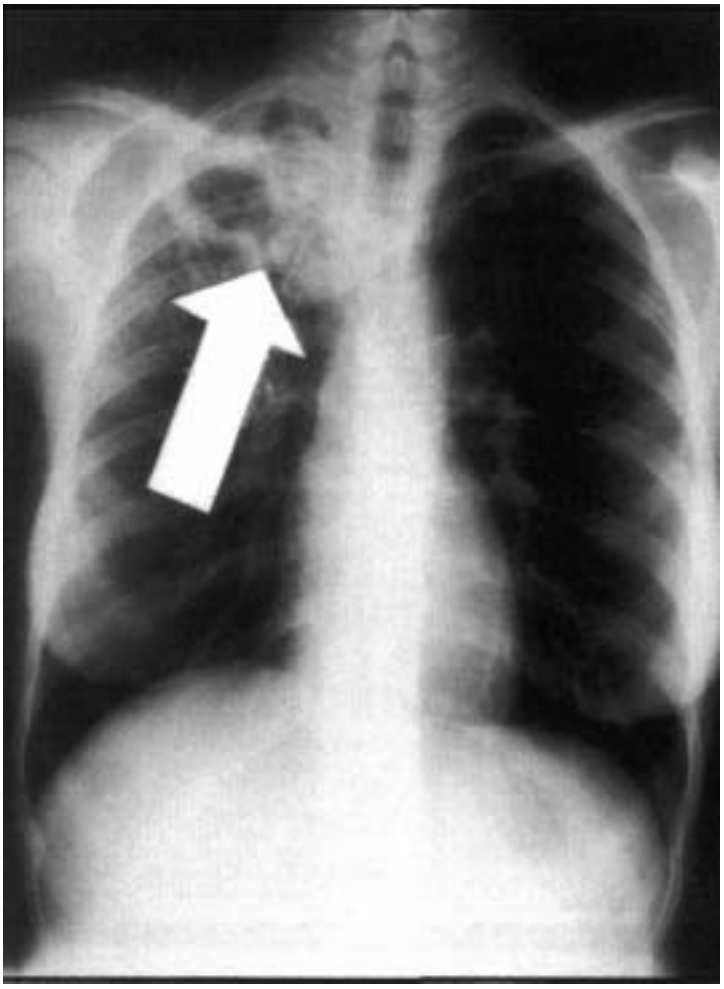
Tuberculosis in Lungs

Damage caused by Active TB Disease in adult lung





Signs of Active TB Disease in Chest X-Ray